

UNIVERSITÄT BERN

Bern Hip Symposium 2020

Followup of Patient from Live Surgery Bern Hip Symposium 2018

Department of Orthopedic Surgery, Inselspital, University of Bern



VIDEOS

Click on the desired video from Bern Hip Symposium to play it.

ALL

SYMPOSIUM 2018

P SYMPOSIUM BERN

SYMPOSIUM 2016

SURGICAL TECHNIQUES

LIVE SURGERY

HISTORY

TV

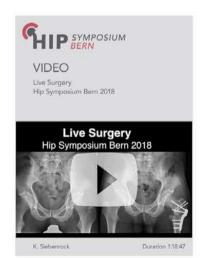



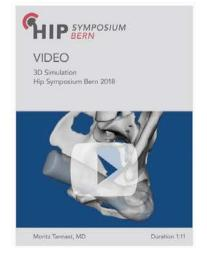





UNIVERSITÄT BERN

Diagnosis

- Steroid induced focal avascular necrosis of the anteromedial femoral head
 - ARCO Stage 2
- Anterior intraarticular impingement associated with cam-deformity and valgus deformity

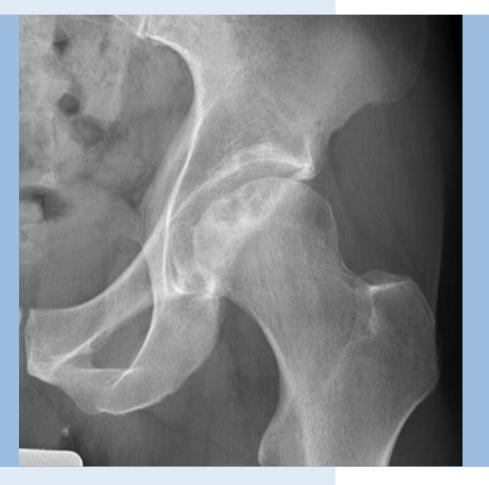

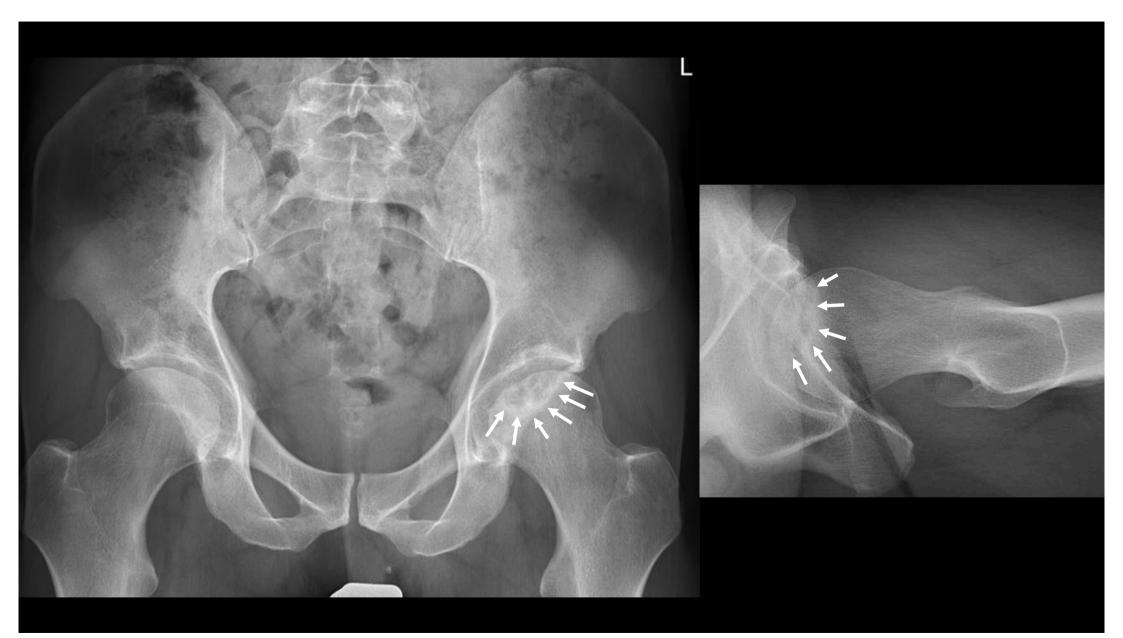

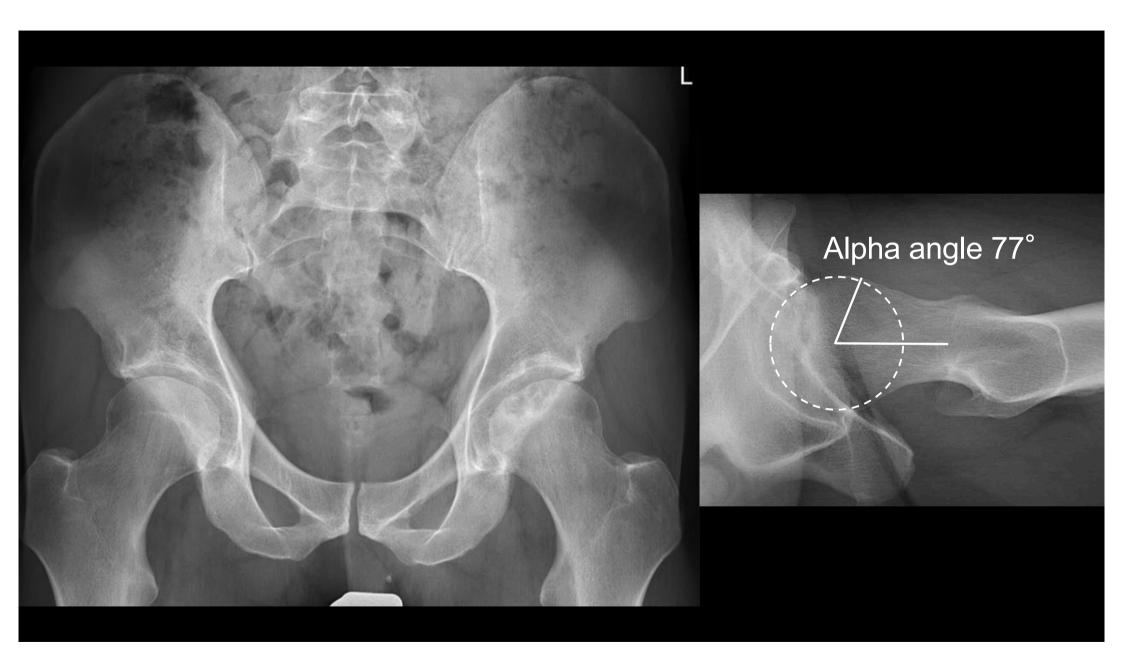

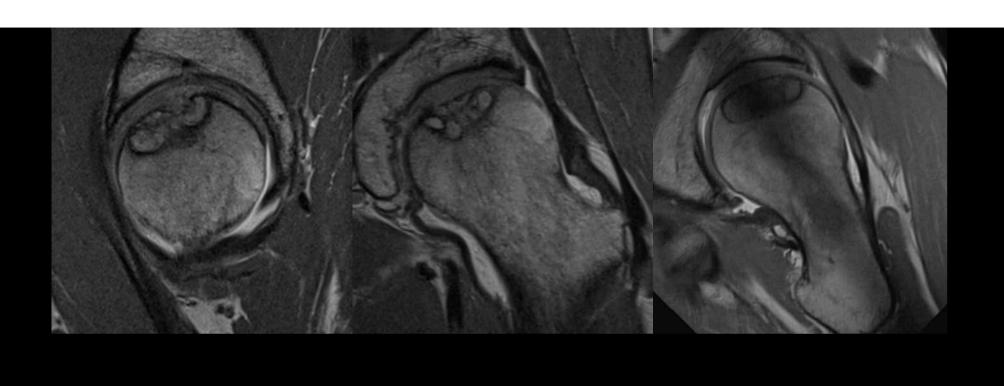

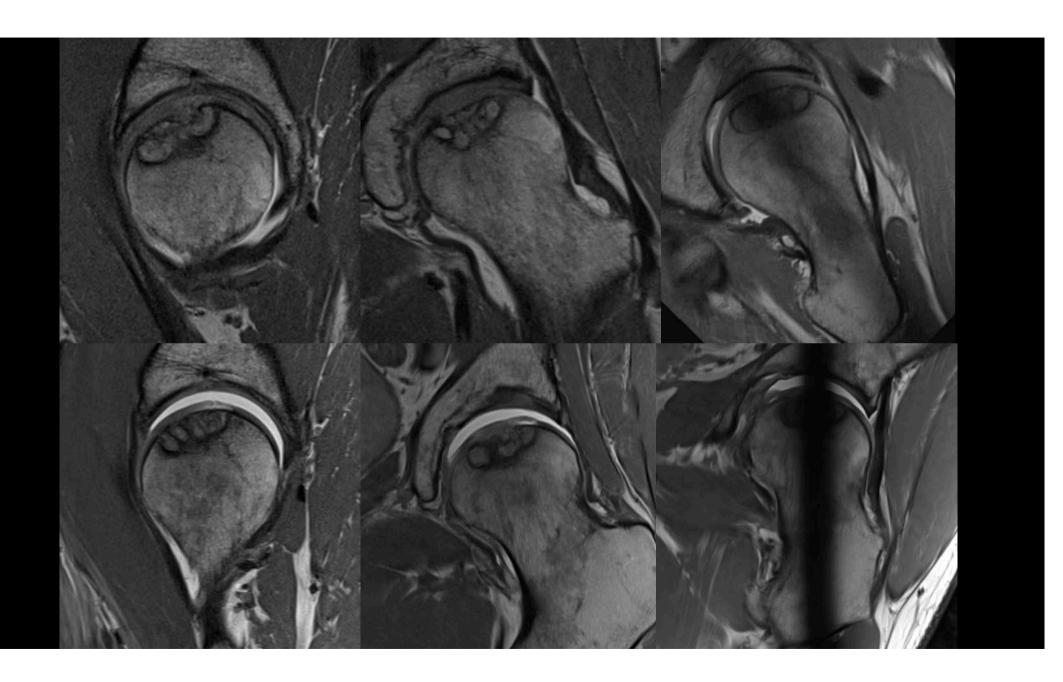

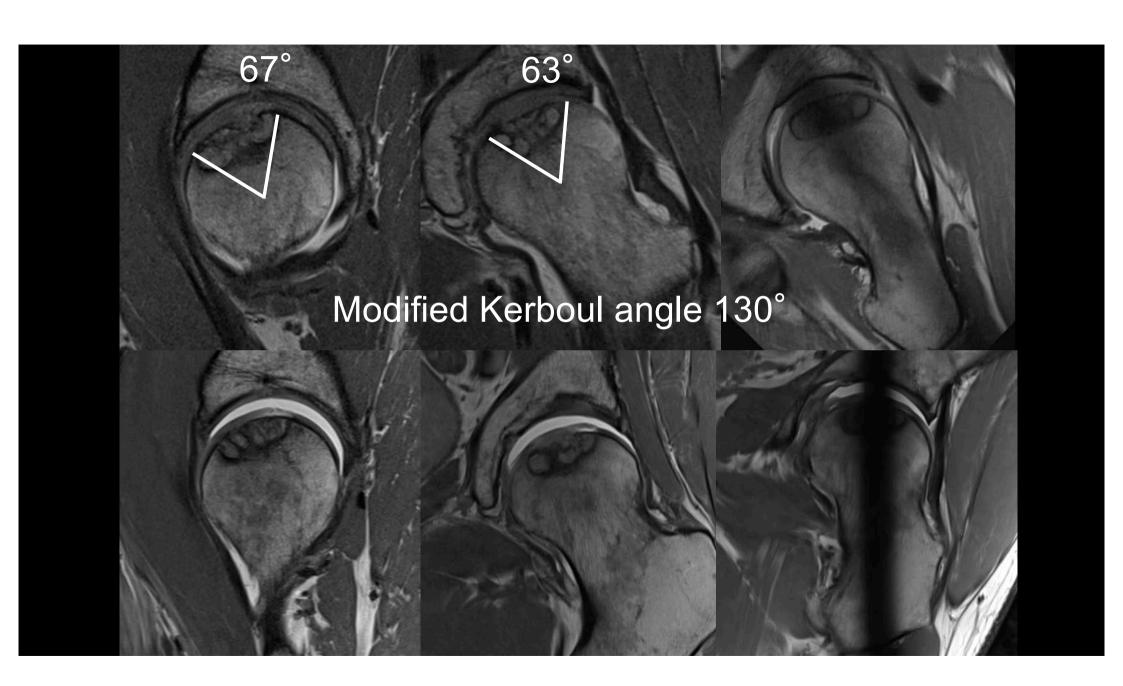

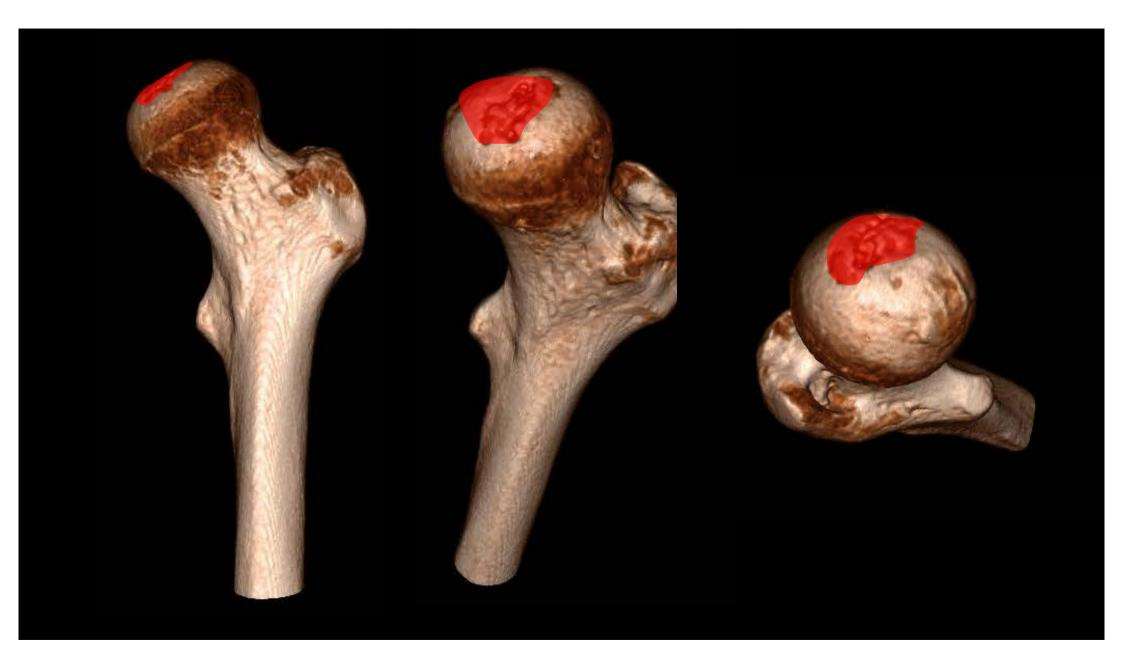





UNIVERSITÄ BERN

- > Revascularize the necrotic zone
- > Perform cartilage treatment
- > Address the anterior impingement
- Rotate the necrotic area outside of the main weight bearing area

- > Surgical hip dislocation
- > 'Trap-door' procedure
- > Varus intertrochanteric osteotomy

Varisation 15°





